\$ sciendo

ACTA MEDICA TRANSILVANICA June 26(2):26-29 DOI: 10.2478/amtsb-2021-0028 Online ISSN 2285-7079

# THE ROLE OF CARDIAC MAGNETIC RESONANCE IN PATIENTS WITH DILATED CARDIOMIOPATHY

### GEORGIANA BĂLȚAT<sup>1</sup>, IOAN MANIȚIU<sup>2</sup>, MONICA YEPEZ BENAVIDES<sup>3</sup>, CORNEL IOAN BITEA<sup>4</sup>, DENISA DINCĂ<sup>5</sup>, GABRIELA EMINOVICI<sup>6</sup>, MINODORA TEODORU<sup>7</sup>

<sup>1.2,4,6,7</sup> "Lucian Blaga" University of Sibiu, <sup>1,3,4</sup> Sibiu Emergency Clinical Hospital, The invasive and non-invasive research centre in the field of cardiac and vascular pathology in adults – CVASIC, <sup>1,4,5,6,7</sup>Sibiu Emergency Clinical Hospital

Keywords: dilated cardiomyopathy, cardiac magnetic resonance, myocardial fibrosis, late gadolinium enhancement, T1-mapping Abstract: Dilated cardiomyopathy (DCM) has an increased risk of heart failure, malignant ventricular arrhythmias, including sudden cardiac death, being the most common cause of heart transplantation. Cardiac magnetic resonance imaging (CMR) is the gold standard technique for assessing left and right ventricular function; the major advantage of CMR is the possibility of tissue characterization, highlighting the replacement of myocardial fibrosis (late gadolinium enhancement - LGE technique) and the interstitial and perivascular reactive fibrosis (mapping techniques - T1 mapping, T2-mapping, T2 \* -mapping). Myocardial fibrosis pattern helps to establish the DCM aetiology and has prognostic and therapeutic implications. LGE presence is associated with a weaker therapeutic response and an increased risk of complex ventricular arrhythmias. At the same time, LGE absence associated with the presence of reactive fibrosis quantified by mapping techniques and especially by increasing myocardial extracellular volume, identifies patients with potentially favourable response to optimal drug therapy and cardiac resynchronization therapy.

### INTRODUCTION

Dilated cardiomyopathy (DCM) is characterized by left ventricle (LV) dilation associated with impaired systolic function in the absence of abnormal pre loading or post loading conditions (e.g., uncontrolled hypertension, primary heart valve disease, congenital heart disease) or significant coronary heart disease.(1) In clinical practice, DCM should not be a final diagnosis, but a starting point for further etiopathogenetic investigations.

This explains the complex evaluation of patients with DCM: laboratory tests, electrocardiography (EKG), Holter EKG, cardiopulmonary exercise testing, imaging investigations (echocardiography, cardiac magnetic resonance) and invasive diagnostic techniques (coronary angiography, endomyocardial biopsy).

Given that the most common cause of left ventricular dilation is coronary heart disease, DCM is commonly classified as ischemic or non-ischemic. In this article by non-ischemic DCM we refer only to primary, idiopathic DCM.

CMR has a growing impact on DCM evaluation in terms of aetiology, risk stratification and therapeutic approach (2), being complementary to echocardiography.

CMR is widely accepted as the reference standard for quantifying cardiac chamber size and left and right ventricular ejection fraction. In addition, tissue characterization techniques such as late gadolinium enhancement – LGE and other quantitative parameters such as T1 -mapping, both native and with extracellular volume measurement, T2-mapping and T2- \* mapping were validated against the histological examination in a wide range of clinical scenarios.(2)

Many studies have shown important correlations between various changes identified in cardiac MRI and cardiovascular morbidity and mortality. Some parameters are independent predictors of malignant ventricular rhythm disorders, with a risk of sudden cardiac death (SCD), or for non-responder status to cardiac resynchronization therapy.

#### AIM

The aim of this paper is to highlight the importance of cardiac MRI in patients with DCM in terms of aetiology evaluation, risk stratification, prognosis assessment and establishing the optimal therapeutic conduct based on scientific data.

### MATERIALS AND METHODS

PubMed, Science Direct and Medscape search engines were used, using as keywords: non-ischemic and ischemic dilated cardiomyopathy, CMR, LGE, T1-mapping, ventricular arrhythmia, sudden cardiac death.

Published reports, including reviews and original articles, regarding CMR in non-ischemic DCM and ischemic DCM and European and American Societies of Cardiology heart failure and sudden cardiac death Guidelines were evaluated.

The prognostic correlations were followed, according to the ejection fraction, LGE, myocardial extracellular volume highlighted by the mapping techniques. Also, we tried to show the therapeutic implications of the CMR pathological aspects.

### **RESULTS AND DISCUSSIONS**

Data analysis results and discussions will be organized as a comparative presentation between non-ischemic DCM and ischemic DCM. Table no. 1 highlights the changes identified on the CMR cine sequences, table no. 2 shows the changes on the LGE sequences and table no. 3 summarizes the data on the T1 mapping technique of myocardial tissue characterization.

<sup>&</sup>lt;sup>1</sup>Corresponding author: Georgiana Bălțat, B-dul. Corneliu Coposu, Nr. 2-4, Sibiu, România, E-mail: baltat.georgi@gmail.com, Phone: +40743 17756 Article received on 06.11.2020 and accepted for publication on 03.05.2021

# **CLINICAL ASPECTS**

### Table no. 1. CMR cine sequences changes in non-ischemic DCM versus ischemic DCM

Cardiac MRI cine sequences - structural and functional cardiac information, being complementary to echocardiographic examination			
	Non-ischemic DCM	Ischemic DCM	
1. Cavity dimensions	<ul> <li>Dilated LV (3) (reference range EDV 56-96 ml/m<sup>2</sup>, ESV 14-34 ml/m<sup>2</sup>) (4)</li> <li>Dilated or normal size right ventricle (RV) (3) reference range EDV 48-112 ml/m<sup>2</sup>, ESV 12-52 ml/m<sup>2</sup>) (4)</li> <li>Dilated or normal size left atrium (LA) and right atrium (RA) (3) (reference range LA volume 27-53 mL/m<sup>2</sup>, RA volume (18-90 mL/m<sup>2</sup>) (4)</li> </ul>		
2. LV, RV mass	<ul> <li>Normal LV, RV parietal thickness (3)</li> <li>Increased LV mass (eccentric LV hypertrophy) (3) (reference range 41-81g/m<sup>2</sup>) (4)</li> </ul>	<ul> <li>Low/normal/increased LV, RV parietal thickness (3)</li> <li>Increased LV mass (eccentric LV hypertrophy) (3) (reference range 41-81g/m<sup>2</sup>) (4) or normal LV mass</li> </ul>	
3. Kinetics disorder	<ul> <li>Moderately or severe global LV hypokinesia (3)</li> <li>Interventricular septum (IVS) dyskinesia (frequently associated with branch block and related with myocardial fibrosis degree) (3)</li> </ul>	<ul> <li>Regional hypokinesia corresponding to a coronary territory (3)</li> <li>LV regional akinesia/ regional dyskinesia/ aneurysm (3)</li> </ul>	
4. LV, RV systolic function	<ul> <li>Reduced LV ejection fraction (EF) (3) (reference range 57-77%) (4)</li> <li>Reduced or normal RV ejection fraction (3) (reference range 51-71%) (4)</li> <li>Normal or low stroke volume/ normal or low cardiac output (3)</li> </ul>		
5. Valvulopathy	<ul> <li>Functional mitral and tricuspid regurgitation (mitral and tricuspid ring dilation and LV, RV geometry change) (3)</li> </ul>	<ul> <li>Functional mitral regurgitation (ischaemic mechanism ± mitral ring dilation ± degenerative component) (3)</li> <li>Functional tricuspid regurgitation (3)</li> </ul>	

#### Table no. 2. Localised myocardial fibrosis (scars) evaluation by LGE technique -non-ischemic DCM versus ischemic DCM Late gadolinium enhancement (LGE) sequences – localised fibrosis (repair and replacement fibrosis)

	Late gadoinnum ennancement (LGE) sequences – localised fibr		
1 *	Non-ischemic DCM	Ischemic DCM	
1. Intracavitary thrombus		myocardium, due to the absence of contrast uptake in the avascular	
		ence requires association of anticoagulant treatment for a period of 6	
	months; subsequently imaging re-evaluation is required to determine	<u> </u>	
	In LV and RV walls  Linear or focal LGE present in 30% of patients – typical	In LV and RV walls	
2. LGE location	2 Elitetar of focur EOE present in 50% of patients ()prear	<ul> <li>Subendocardial LGE with varying degree of transmurality in</li> </ul>	
2. LOE location	pattern: mid-wall enhancement most common in IVS	one or more territories of coronary perfusion (correlated with $\sum_{i=1}^{n} \frac{1}{i} \sum_{i=1}^{n} \frac{1}{i} \sum$	
	<ul> <li>middle portion (2) (Figure 1)</li> <li>70% of patients do not have LGE (2)</li> </ul>	kinetic disorder) (2) (Figure 2)	
	➔ 70% of patients do not have LGE (2)	LGE is present in all patients	
		→ LGE over 50% of parietal thickness - low chance of recovery	
		after revascularisation (5) → LGE less than 50% of parietal thickness - intermediate or	
3. Myocardial viability			
tests	Not recommended: no additional information.	good chance of recovery after revascularisation (5)	
		Stress test with dobutamine or vasodilators agents (adenosine,	
		regadenosone, dipyridamole) bring additional diagnostic	
		information on myocardial viability (5)	
4. Correlation with LVEF	The correlation between myocardial scar and LVEF is not as	LGE size and degree of transmurality correlate with low LVEF (1)	
	apparent as in ischemic heart disease, the underlying mechanism		
5.0 1.0 14	<ul> <li>of functional impairment being much more heterogeneous (6,7)</li> <li>Ventricular tachycardia (VT) has a heterogeneous substrate</li> </ul>	➔ Ventricular tachvcardia originates in the subendocardial scar	
5. Correlation with	- · · · · · · · · · · · · · · · · · · ·		
complex ventricular	such as inflammation, fibro-fatty replacement, interstitial	or in the aneurysm formed secondary to myocardial	
arrhythmia	fibrosis and scars (the re-entry phenomenon being the main mechanism of mechanism) (8.0)	infarction.(1)	
	<ul> <li>mechanism of production).(8,9)</li> <li>SCD also occurs in patients with only moderately low</li> </ul>	→ Clear correlation between LGE size and severely reduced	
	LVEF (> 35%) (10-11), and the presence of mid-wall LGE	LVEF (<35%) and the risk of complex ventricular	
	has identified a subgroup of patients at high risk of SCD (1)	arrhythmias.(6,7)	
	→ LGE could be useful for determining the timing of	arrnythmias.(6,7)	
	defibrillator implantation: DCM without LGE - delaying		
	defibrillator implantation, with LVEF reassessment after at		
	least 3 months of optimal medical therapy, because the		
	chance of reverse remodelling is substantial and the risk of		
	arrhythmias is low. DCM with extended LGE - defibrillator		
	implant before discharge due to increased risk of MSC (12)		
According to the current S		medical therapy $\geq 3$ months before prophylactic implantation of the	
		we shown that when a defibrillator was implanted based on low LVEF,	
		-16) One possible explanation for this prognostic difference is that in	
		myocardial scar, consequently increasing the substrate for ventricular	
		ients with non-ischemic DCM had limited benefit from defibrillator	
	antation decision was based only on low EF according to current guide		
6. Ventricular	Transcateter ablation has been shown to be ineffective in patients	Endo- versus epicardial scar location was important to determine the	
arrhythmias ablation	with predominantly intramural scars (mid-wall).(3)	optimal ablation approach.(3)	
therapy	I	T T T T T T T T T T T T T T T T T T T	
7. Cardiac	→ Patients without LGE had a significant better evolution after	resynchronization therapy compared to those with LGE or those who	
resynchronization	performed this therapy non-LGE-guided.(21)		
	→ LGE guided implantation of the biventricular pacemaker has been associated with a significant improvement in the identification of		
therapy response	LGE guided implantation of the biventricular pacemaker has been been been been been been been bee	been associated with a significant improvement in the identification of	

### Table no. 3 Diffuse myocardial fibrosis evaluation by T1 mapping - non-ischemic DCM versus ischemic DCM

Native and post contrast T1-mapping - measurement of T1 relaxation time and extracellular volume (ECV) → Native T1 values are influenced by: magnetic field strength (higher T1 values on 3T compared to 1.5T), sequence used (MOLLI or ShMOLLI), cardiac cycle

phase (diastole or systole) and measurement region (22) Increased native T1 time is determined by: oedema (acute myocardial infarction or inflammation), increase of interstitial space (fibrosis – chronic myocardial • infarction, cardiomyopathy, amyloid deposition) (23)

• Decreased native T1 time is determined by: lipid overload (Anderson Fabry disease, lipomatous metaplasia in chronic myocardial infarction), iron overload (hemochromatosis)

T1 post contrast mapping is used to calculate ECV according to the formula:

ECV= (1-hematocrit) \* [(1 / post contrast T1 myocardial - 1 / native T1 myocardial)] / (1 / post contrast T1 blood-1 / native T1 blood)

ECV is a marker of myocardial tissue remodelling, with normal values in healthy patients in a 1.5T magnetic field being 25.3 ± 3.5% (24)

Non-ischemic DCM	Ischemic DCM
Native T1 has high values and correlates with ventricular walls thickness (23)	Native T1 is elevated in acute myocardial infarction regardless of its form,

AMT, vol. 26, no. 2, 2021, p. 27

## **CLINICAL ASPECTS**

	STEMI or non-STEMI. The distinction between acute versus chronic myocardial infarction is difficult to make: the T1 time has higher values in the acute phase compared to the chronic phase, but at present no cut-off values are validated for differentiation (23)
<ul> <li>ECV is elevated and reflects high amounts of myocardial collagen (25) (figure no.1)</li> <li>ECV can serve as a non-invasive imaging biomarker to monitor therapy response (drugs or cardiac resynchronization) and to help in risk stratifying in different stages of the disease (25)</li> </ul>	<u>Acute myocardial infarction</u> : increased native T1 and increased ECV (58.5 $\pm$ 7.6%). Peculiarity: pseudonormalization of T1 time occurs in case of microvascular obstruction located in the center of the infarcted area or shortening of T1 time in case of intramyocardial haemorrhage, due to methemoglobin accumulation (23) (figure no. 2)
ECV has values similar to those of patients with hypertrophic cardiomyopathy (28 $\pm$ 4% - 1.5T) (23)	<u>Chronic myocardial infarction</u> : native T1 time is increased (fibrous scar) but has lower and less extensive values compared to the acute phase. Particularity: the central portion of the infarcted area with very low T1 values (230-350 ms at 1.5T) highlights lipomatous metaplasia in chronic myocardial infarction, which plays an important role in the occurrence of post-myocardial infarction arrhythmias. (26,27) (figure no. 2)

Figure no. 1 (23) Representative examples in short axis views for non-ischemic CMD: A – mid-wall LGE in IVS; C without LGE, B - increased values of native T1 time in the IVS (1000-1200ms); D - increased ECV values (red areas represent ECV> 30%) (D)

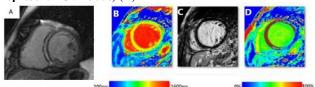

Figure no. 2 (23) CMR tissue characterization in a patient with anteroseptal chronic myocardial infarction: area with low native T1 values (A) in the IVS (green arrow) corresponding to lipomatous metaplasia from chronic myocardial infarction. Acute myocardial infarction in the lateral wall (B) with an area of periinfarct oedema visualized on the native T1 sequence. C - Red areas correspond to VEC > 30%.

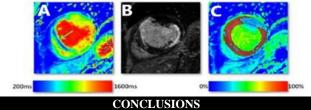

In conclusion, CMR is a very useful imaging technique for patient's evaluation with ischemic and nonischemic DCM, having a major role in the quantifying cardiac function, but especially in myocardium tissue characterization.

All this information is particularly useful in clinical practice, because it allows patients risk-stratification according to myocardial damage. This way, a more individualized therapeutic decision can be made, with therapies prioritisation according to patient's risk: optimal drug therapy associated or not with cardiac resynchronization therapy and complex ventricular arrhythmias therapy (radiofrequency ablation and / or cardio defibrillator implantation as primary prophylaxis of SCD).

### REFERENCES

- Marthe AJ. Becker, Jan H. Cornel, Peter M. van de Ven, Albert C. van Rossum, Cornelis P. Allaart, Tjeerd Germans. The Prognostic Value of Late Gadolinium-Enhanced Cardiac Magnetic Resonance Imaging in Nonischemic Dilated Cardiomyopathy. JACC Cardiovasc Imaging. 2018 Sep;11(9):1274-1284. doi: 10.1016/j.jcmg.2018.03.006.
- Patel, AR Kramer CM. Role of Cardiac Magnetic Resonance in the Diagnosis and Prognosis of Non-Ischemic Cardiomyopathy. JACC Cardiovasc Imaging. 2017 October;10(10 Pt A):1180–1193.

doi:10.1016/j.jcmg.2017.08.005.

- 3. Bogaert J, Dymarkowski S, Taylor AM et al. Clinical Cardiac MRI. second edition. Leuven:Springer; 2012.
- 4. Myerson SG, Francis J, Neubauer S. Carrdiovascular Magnetic Resonance. Chapter 6. Ischaemic heart disease. Myocardial viability; 2010. p. 162-163.
- 5. Pettersen SE, Khanji MY, Plein S, Lancelloti P, Bucciarelli-Duci C. European Association of Cardiovascular Imaging expedet consensus paper: a review of cardiovascular comprehensive magnetic resonance normal values of cardiac chamber size and aortic root in adults and recommendations for grading severity. European Heart Journal - Cardiovascular Imaging. 2019 20(12):1321-1331. December: https://doi.org/10.1093/ehjci/jez232.
- Felker GM, Thompson RE, Hare JM, et al. Underlying causes and long-term survival in patients with initially unexplained cardiomyopathy. N Engl J Med. 2000;342:1077-84.
- Disertori M, Quintarelli S, Mazzola S, Favalli V, Narula N, Arbustini E. The need to modify patient selection to improve the benefits of implantable cardioverterdefibrillator for primary prevention of sudden death in nonischaemic dilated cardiomyopathy. Europace. 2013;15:1693-701.
- 8. Nakahara S, Tung R, Ramirez RJ, et al. Characterization of the arrhythmogenic substrate in ischemic and nonischemic cardiomyopathy implications for catheter ablation of hemodynamically unstable ventricular tachycardia. J Am Coll Cardiol. 2010;55:2355-65.
- 9. Hsia HH, Callans DJ, Marchlinski FE. Characterization of endocardial electrophysiological substrate in patients with nonischemic cardiomyopathy and monomorphic ventricular tachycardia. Circulation. 2003;108:704-10.
- Gorgels AP, Gijsbers C, de Vreede- Swagemakers J, Lousberg A, Wellens HJ. Out-ofhospital cardiac arrest: the relevance of heart failure. The Maastricht Circulatory Arrest Registry. Eur Heart J. 2003;24:1204-9.
- 11. Stecker EC, Vickers C, Waltz J, et al. Populationbased analysis of sudden cardiac death with and without left ventricular systolic dysfunction: two-year findings from the Oregon Sudden Unexpected Death Study. J Am Coll Cardiol. 2006;47:1161-6.
- 12. Ponikowski P, Voors AA, Anker SD, et al. 2016ESC Guidelines for the diagnosis and treatment of acute and chronic heart failure: the task force forthe diagnosis and treatment of acute and chronic heart failure of the European Society of Cardiology (ESC) developed with the special contribution of the Heart Failure Association (HFA) of the ESC. Eur Heart J. 2016;37:2129-200.
- 13. Priori SG, Blomstrom-Lundqvist C, Mazzanti A, et al. 2015 ESC Guidelines for the management of patients with ventricular arrhythmias and the prevention of sudden cardiac death: the Task Force for the Management of

AMT, vol. 26, no. 2, 2021, p. 28

Patients with Ventricular Arrhythmias and the Prevention of Sudden Cardiac Death of the European Society of Cardiology (ESC). Eur Heart J. 2015;36:2793-867.

- 14. Moss AJ, Zareba W, Hall WJ, et al. Prophylactic implantation of a defibrillator in patients with myocardial infarction and reduced ejection fraction. N Engl J Med 2002;346:877-83.
- 15. Bardy GH, Lee KL, Mark DB, et al. Amiodarone or an implantable cardioverter-defibrillator for congestive heart failure. N Engl J Med. 2005;352:225-37.
- Kober L, Thune JJ, Nielsen JC, et al. Defibrillator implantation in patients with nonischemic systolic heart failure. N Engl J Med. 2016;375:1221-30.
- Nijveldt R, Beek AM, Hirsch A, et al. Functional recovery after acute myocardial infarction: comparison between angiography, electrocardiography, and cardiovascular magnetic resonance measures of microvascular injury. J Am Coll Cardiol. 2008;52:181-9.
- Nijveldt R, van der Vleuten PA, Hirsch A, et al. Early electrocardiographic findings and MR imaging-verified microvascular injury and myocardial infarct size. J Am Coll Cardiol Img. 2009;2:1187-94.
- 19. Epstein AE, DiMarco JP, Ellenbogen KA, et al. 2012 ACCF/AHA/HRS focused update incorporated into the ACCF/AHA/HRS 2008 guidelines for device-based therapy of cardiac rhythm abnormalities: a report of the American College of Cardiology Foundation/American Heart Association Task Force on Practice Guidelines and the Heart Rhythm Society. J Am Coll Cardiol. 2013;61:e6-75.
- 20. Ponikowski P, Voors AA, Anker SD, et al. 2016ESC Guidelines for the diagnosis and treatment of acute and chronic heart failure: the task force for the diagnosis and treatment of acute and chronic heart failure of the European Society of Cardiology (ESC) developed with the special contribution of the Heart Failure Association (HFA) of the ESC. Eur Heart J. 2016;37:2129-200.
- Leyva F, Taylor RJ, Foley PW, et al. Left ventricular midwall fibrosis as a predictor of mortality and morbidity after cardiac resynchronization therapy in patients with nonischemic cardiomyopathy. Journal of the American College of Cardiology. 2012;60:1659-67. [PubMed: 23021326]
- 22. Kawel N, Nacif M, Zavodni A, Jones J, Liu S, Sibley CT, Bluemke DA. T1 mapping of the myocardium: intraindividual assessment of the effect of field strength, cardiac cycle and variation by myocardial region. J Cardiovasc Magn Reson. 2012;14:27.
- Philip Haaf, Pankaj Garg, Daniel R. Messroghli, David A. Broadbent, John P. Greenwood, Sven Plein. Cardiac T1 Mapping and Extracellular Volume (ECV) in clinical practice: a comprehensive review. Journal of Cardiovascular Magnetic Resonance. 2016;18:89DOI 10.1186/s12968-016-0308-4.
- 24. Sado DM, Flett AS, Banypersad SM, White SK, Maestrini V, Quarta G, Lachmann RH, Murphy E, Mehta A, Hughes DA, McKenna WJ, Taylor AM, Hausenloy DJ, Hawkins PN, Elliott PM, Moon JC. Cardiovascular magnetic resonance measurement of myocardial extracellular volume in health and disease. Heart. 2012;98:1436-41.
- 25. aus dem Siepen F, Buss SJ, Messroghli D, Andre F, Lossnitzer D, Seitz S, Keller M, Schnabel PA, Giannitsis E, Korosoglou G, Katus HA, Steen H. T1 mapping in dilated cardiomyopathy with cardiac magnetic resonance: quantification of diffuse myocardial fibrosis and comparison with endomyocardial biopsy. Eur Heart J Cardiovasc Imaging. 2015;16:210-6.

- h-Ici DO, Jeuthe S, Al-Wakeel N, Berger F, Kuehne T, Kozerke S, Messroghli DR. T1 mapping in ischaemic heart disease. Eur Heart J Cardiovasc Imag. 2014;15:597-602.
- 27. Ferreira VM, Holloway CJ, Piechnik SK, Karamitsos TD, Neubauer S. Is it really fat? Ask a T1- map. Eur Heart J Cardiovasc Imaging. 2013;14:1060.